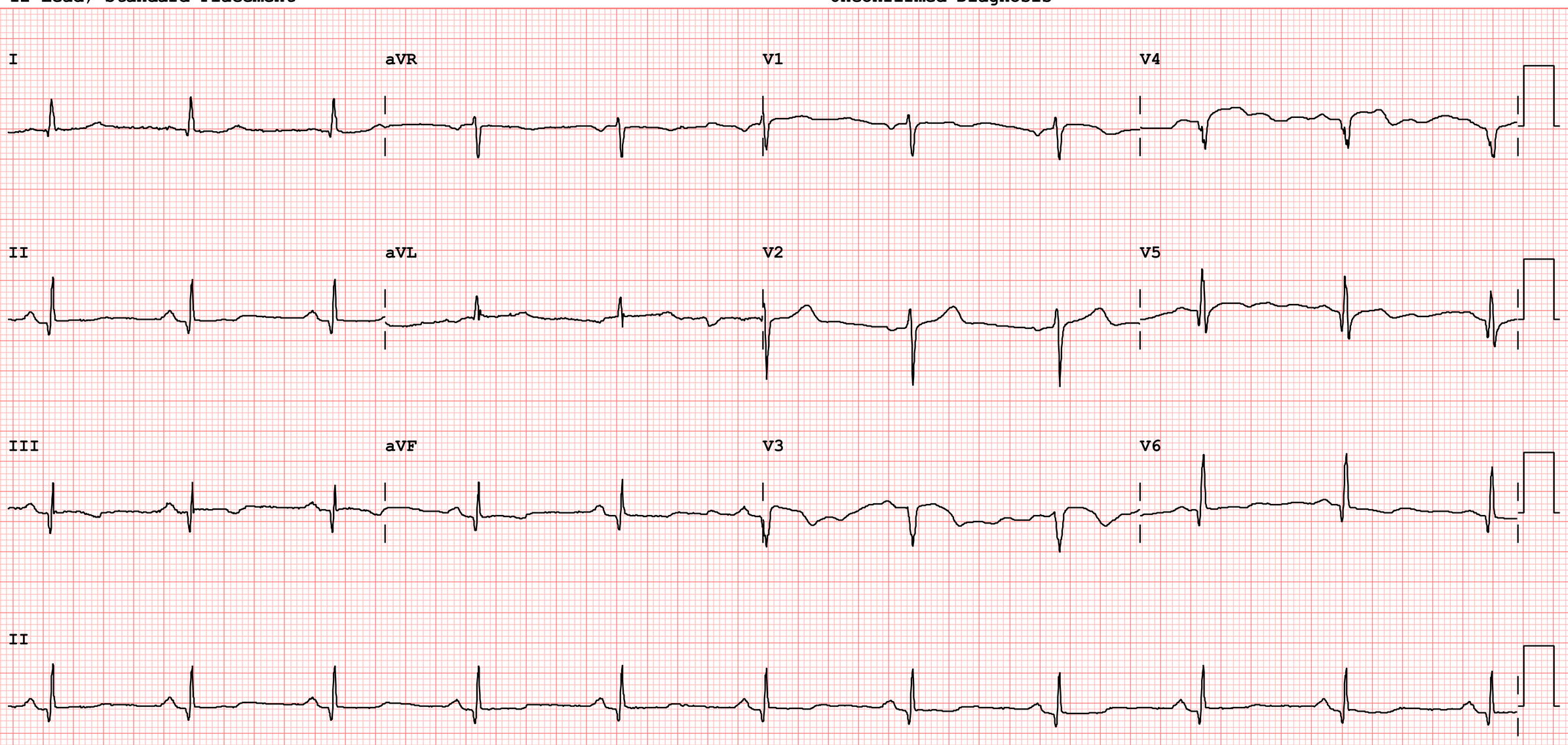
VANUKURI VENKATNARSAIAH 05/10/2020 10:27:53

70 Years Male SRINIVASA HEART CENTRE,HNK,WGL.

Rate	63	. SINUS RHYTHM	normal P axis, V-rate 50- 99
RR	952	. PROBABLE LEFT ATRIAL ENLARGEMENT	P >50mS, <-0.10mV V1
PR	166	. INFERIOR INFARCT, OLD	Q >35mS, II III aVF
QRSD	91	. ANTERIOR INFARCT, OLD	Q >40mS, abnormal ST-T, V2-V5
QT	443		
QTcB	454		
QTcF	450		
--AXIS--			
P	77		
QRS	-2		
T	0		

- ABNORMAL ECG -

12 Lead; Standard Placement Unconfirmed Diagnosis



Device: Speed: 25 mm/sec Limb: 10 mm/mV Chest: 10.0 mm/mV F 60~ 0.15-150 Hz 100B CL P?